



Revista Colombiana de Anestesiología

Colombian Journal of Anesthesiology

www.revcolanest.com.co



Scientific and Technological Research

Ultrasound guided supraclavicular perivascular block. Anatomical, technical medial approach description and changes in regional perfusion[☆]



Ana Eugenia Herrera^a, Viviana Mojica^a, Daniela Nieuwveld^a, Alberto Prats-Galino^{a,b}, Ana María López^c, Xavier Sala-Blanch^{a,c,*}

^a School of Medicine, Universitat de Barcelona, Barcelona, Spain

^b Laboratory of Surgical NeuroAnatomy (LSNA), Barcelona, Spain

^c Hospital Clínic de Barcelona, Universitat de Barcelona, Barcelona, Spain

ARTICLE INFO

Article history:

Received 14 October 2016

Accepted 30 June 2017

Available online 12 September 2017

Keywords:

Nerve block

Body temperature

Autonomic nerve block

Brachial plexus

Ultrasound

ABSTRACT

Introduction: Supraclavicular block is usually performed using a lateral to medial approach, although a medial to lateral approach is also feasible. Block onset may be evaluated through the sympathetic effect associated with the sensitive and motor blockade.

Objective: To describe the ultrasound-guided supraclavicular block using a medial approach, evaluating the sensitive, motor, and sympathetic block onset.

Materials and methods: An ultrasound-guided supraclavicular block was performed in a fresh cadaver with 20 ml volume (2 ml of iodine and 1 ml of methylene blue). A CT scan was performed and sagittal sections were obtained. The clinical phase included 10 patients undergoing a medial approach block; the onset of the block was evaluated based on a motor, sensory and sympathetic assessment (measuring flow changes in the humeral artery, the palmar temperature, and the perfusion index).

Results: Adequate distribution of the contrast medium was observed in the cadaver, with complete spread through the brachial plexus, both in terms of the CT-reconstruction as in the anatomical cross sections. A significant change in all the sympathetic block parameters was observed 5 min after the block: temperature ($32.5 \pm 1.8^\circ\text{C}$ to $33.4 \pm 1.7^\circ\text{C}$; $p = 0.047$), humeral arterial flow (105 ± 70 ml/min to 192 ± 97 ml/min; $p = 0.007$), and thumb perfusion index (5 ± 3 to $10 \pm 3\%$; $p = 0.002$). The block was effective and uneventful in all patients.

Conclusions: This supraclavicular approach achieves a homogeneous distribution throughout the brachial plexus, with high anesthetic efficacy. Regional changes secondary to the sympathetic block occur early after the block.

© 2017 Sociedad Colombiana de Anestesiología y Reanimación. Published by Elsevier España, S.L.U. This is an open access article under the CC BY-NC-ND license (<http://creativecommons.org/licenses/by-nc-nd/4.0/>).

[☆] Please cite this article as: Herrera AE, Mojica V, Nieuwveld D, Prats-Galino A, López AM, Sala-Blanch X. Bloqueo supraclavicular ecoguiado por abordaje perivascular medial. Descripción anatómica, técnica de bloqueo y cambios de perfusión regionales. Rev Colomb Anestesiología. 2017;45:272-279.

* Corresponding author at: Servicio de Anestesiología, Hospital Clínic, Universitat de Barcelona, C/Villarroel 170, 08036, Barcelona, Spain. E-mail address: xsala@clinic.ub.es (X. Sala-Blanch).

Bloqueo supraclavicular ecoguiado por abordaje perivascular medial. Descripción anatómica, técnica de bloqueo y cambios de perfusión regionales

R E S U M E N

Palabras clave:

Bloqueo nervioso
Temperatura corporal
Bloqueo nervioso simpático
Plexo braquial
Ultrasonido

Introducción: El bloqueo supraclavicular habitualmente se realiza mediante abordaje lateral a medial, si bien puede realizarse de medial a lateral y su instauración puede evaluarse por el efecto simpático asociado al bloqueo sensitivo y motor.

Objetivo: Describir el bloqueo supraclavicular ecoguiado por abordaje medial evaluando la instauración del bloqueo sensitivo, motor y simpático.

Materiales y métodos: Se realizó el bloqueo supraclavicular ecoguiado en cadáver fresco con 20 ml de volumen (con 2 ml de yodo y 1 ml de azul de metileno). Se realizó una tomografía computarizada y posteriormente cortes anatómicos sagitales. En la fase clínica se incluyeron diez pacientes a quienes se les realizó el bloqueo y posteriormente se evaluó la instauración del bloqueo con valoración sensitiva, motora y simpática (cambios en flujo arterial humeral, temperatura palmar y el índice de perfusión).

Resultados: En el cadáver se evidenció una adecuada distribución del medio de contraste bañando la totalidad del plexo braquial, tanto en la reconstrucción tomográfica como en los cortes seccionales anatómicos. A los 5 minutos del bloqueo se observó un cambio significativo de todos los parámetros de bloqueo simpático: temperatura ($32,5 \pm 1,8^\circ\text{C}$ a $33,4 \pm 1,7^\circ\text{C}$; $p = 0,047$), flujo arterial humeral (105 ± 70 ml/min a 192 ± 97 ml/min; $p = 0,007$) e índice de perfusión del pulgar (5 ± 3 a $10 \pm 3\%$; $p = 0,002$). El bloqueo fue efectivo en todos los pacientes y sin complicaciones.

Conclusiones: El abordaje supraclavicular propuesto logra una correcta distribución en el plexo braquial con elevada eficacia anestésica. Los cambios regionales secundarios al bloqueo simpático son precoces tras el bloqueo.

© 2017 Sociedad Colombiana de Anestesiología y Reanimación. Publicado por Elsevier España, S.L.U. Este es un artículo Open Access bajo la licencia CC BY-NC-ND (<http://creativecommons.org/licenses/by-nc-nd/4.0/>).

Introduction

The supraclavicular access of the brachial plexus (BP) is an option for upper extremity surgical procedures.¹⁻⁵ Initially, supraclavicular block (SCB) was widely popularized by Kulenkampff⁵ as a result of its high effectiveness since all the trunks of the plexus are closely bundled above the first rib and behind the pulse of the subclavian artery. Multiple supraclavicular (SC) approaches to the brachial plexus (BP) were described during the era of neurostimulation, based on the cutaneous point of entry and the direction of the needle.⁵⁻⁸ The perivascular technique described by Winnie relied on the idea of the neurovascular sheath to account for the clinical behavior and the efficacy of the block through a single point injection of the anesthetic agent, allowing for a distribution among the trunks and the divisions of the plexus.⁶ However, the high incidence of complications and side effects (arterial puncture, dysphonia secondary to recurrent laryngeal nerve block, hemidiaphragmatic paralysis due to ipsilateral phrenic nerve block, Horner's syndrome, pneumothorax as a result of accidental pleural puncture, and peripheral nerve injury neuropathy) led to the discontinuation of the technique.⁹

The SC approaches were reintroduced after the advent of ultrasound because of a significantly improved safety from visualizing the potentially vulnerable anatomical structures.⁹⁻¹⁵ The visualization through the short axis of the supraclavicular plexus is achieved using a lineal probe and

using an in-plane approach the needle may be directed from lateral to medial (external to internal) until it reaches the lower trunk "corner pocket". However, a medial to lateral (internal to external) approach is also feasible. Whilst this latter approach has been reported, the references about the description of the technique and final needle position are limited.^{9,12,14}

Traditionally, the onset of regional blocks is determined through clinical parameters that evaluate the patient in response to a sensitive stimulus (cold or piercing) and the muscle contraction capacity (motor).^{4,9-11} When blocking the sympathetic nerve fibers, vasodilatation and increased blood flow of the blocked extremity follows. These regional hemodynamic alterations can be measured non-invasively via the skin temperature (T°), the perfusion index (PI), and the humeral arterial flow (HAF).¹⁶⁻¹⁹ These changes have not yet been reported with respect to the SCB.

The purpose of this trial was to present an anatomical description of the ultrasound-guided supraclavicular block using a medial approach (MSCB) in a cadaver, evaluating its clinical evolution through a sensitive, motor, and sympathetic regional evaluation in an initial group of patients.

Methodology

Phase one: anatomical

Upon approval by the appropriate Ethics and Scientific Committee (ESC), ultrasound-guided MSCB was performed on a

cadaver, using a high frequency lineal probe (6–13 MHz) and a portable ultrasound machine (HFL 38X and M Turbo; Sonosite Inc., Bothell, WA, USA). A 50 mm neurostimulation needle (Stimuplex D, Braun, Melsungen, Germany) was used. The ultrasound probe was initially placed parallel to the clavicle inside the supraclavicular fossa (obtaining an intermediate plane involving the three axes: axial, sagittal, and coronal) to identify the BP at the SC level with its three trunks (upper, middle and lower). With the pleura protected by the first rib and the subclavian artery above the rib, the needle was advanced from medial to lateral, passing between the subclavian artery (medial) and the BP (lateral). The objective was to reach the area proximal to the lower trunk of the BP under direct vision of the tip of the needle and, at this point, lateral to the subclavian artery and medial to the brachial plexus, 20 ml of solution (17 ml NaCl 0.9% + 2 ml of iodine contrast + 1 ml methylene blue) were administered (Fig. 1). A CT-scan of the SC area was obtained for future digital reconstruction and identification of the distribution of the contrast medium. Later on, the anatomical specimen was frozen (at -20°C over 48 h) and sagittal sections were obtained (2–2.5 cm) and photographed for evaluating the distribution of the contrast medium administered with respect to the BP.

Phase two: case series

An observational study was done of a series of cases with prior approval by the appropriate ESC and following acceptance and signature of the participant's informed consent. A MSCB was then performed in 10 adult ASA I–III patients that required upper extremity surgery. The exclusion criteria were as follows: patients with peripheral vascular disease, allergy to local anesthetic agents (LA), pregnancy, and coagulopathies.

The MSCB was administered in the blocks room (constant room temperature of 24°C). The patients underwent constant non-invasive monitoring, and intravenous access was placed on the opposite upper extremity, with 1.2 mg of midazolam administered as needed, prior to the block. A pulse oximeter was placed (Oxy-100 pulse oximeter, GIMA S.p.A. Italy) on the thumb of the hand of the same side to be blocked and another one was placed in the contralateral thumb to measure the pulsatility index % (PI). The PI represents the relationship between the pulsatile and the non-pulsatile component of the pulse oximetry wave.¹⁶ Additionally, a palmar cutaneous thermometer was placed on the metacarpal of the third digit on both hands (Phillips Medical Systems, Eindhoven, The Netherlands; $\pm 0.1^{\circ}\text{C}$ reliability) for temperature recording ($^{\circ}\text{C}$). A SonoSite M Turbo ultrasound machine and a lineal probe HFL 38X/13–16 MHz (Sonosite Inc, Bothell, WA, USA) were used. Measurements were taken of the diameter (mm) and the HAF (ml/min) 2 cm proximal to the elbow fold using pulsed-wave Doppler on the extremity to be blocked and the basal diameter and HFA values were determined, in addition to PI and T° . The patient was placed in supine decubitus with the head turned toward the opposite side of the block and the hand pointing toward the knee in order to pull the clavicle down. The SC area was aseptically cleaned followed by a cutaneous infiltration at the puncture site with 1 ml of 2% lidocaine to proceed with the block as described in the anatomical phase. A neurostimulation needle (0.71 $\times$ 50 mm and 22G $\times$ 2 in., Stimuplex D, Braun

Inc., Melsungen, Germany) was used in every case; neurostimulation was used (neurostimulator Stimuplex HNS 12; Braun Inc., Melsungen, Germany) for safety considerations to make sure that the local anesthetic was administered without any motor stimulus at an intensity equal to, or lower than, 0.3 mA (with stimulation parameters of 2 Hz and 100 μs duration). 20 ml of 1.5% mepivacaine were administered in every case.

Time was recorded immediately after injecting the LA and this was considered the onset of post-block time. PI and T° values were recorded after 5 and 15 min, and the humeral diameter and humeral flow were measured 5 min post-block.

The sensory function in response to a pin prick at C6 was evaluated (dorsal aspect of the inter-metacarpal area between the 1st and 2nd digit), C7 (tip of the 3rd digit), C8 (tip of the 5th digit), on a 0 to 3-points scale (0: no sensation at all, 1: painless sensation, 2: mild pain sensation, and 3 the patient had a normal sensation). The motor function was evaluated at the level of C6 (forearm flexion), C7 (forearm extension), and C8 (digit abduction), in a scale from 0 to 3 points (0: absence of strength, 1: decreased strength, and failed to overcome gravity, 2: decreased strength and able to overcome gravity, and 3: normal motor strength). Recordings were made after 5, 15, 25, and 35 min post-block. For clinical purposes, surgical block was achieved when the sensitive and motor block values were 0 or 1 in all areas. The occurrence of post-block neurological deficit was evaluated after 24 h via a telephone call, and at 7 and 30 days in person.

The aim of the study was to describe a wide series of cases. This observational study was intended to evaluate the feasibility of the technique described, considering an initial sample of 10 patients as appropriate. The data were analyzed using the SPSS statistical tool (IBM: Statistical Package for the Social Sciences) and presented in terms of number of patients, mean and interquartile, or means and standard deviation, according to the cases. Comparative intra-group studies were done (basal and post-block) using non-parametric testing of repeated measures (Wilcoxon, Chi square). $p < 0.05$ was considered significant.

Results

Phase one: anatomical

The technical procedure developed uneventfully. The CT-scan 3-D reconstruction showed the periclavicular–cranial spread of the contrast medium (toward the roots of the plexus: C6, C7, C8, and T1) and caudal (at the infraclavicular level to a point next to the choracoid process) (Fig. 2).

The distribution was further verified with the sagittal sections performed, identifying the neurovascular complex and the anatomical relationship of the BP at the periclavicular level. The contrast medium spread throughout the SC region surrounding the upper, middle, and lower trunks (Fig. 3) and longitudinally spread from the roots of the BP (interscalene), to the secondary trunks (infraclavicular).

Phase two: series of cases

10 ASA I–III patients were included for upper limb surgery (4 cases of shoulder and proximal humerus surgery, 1 case of

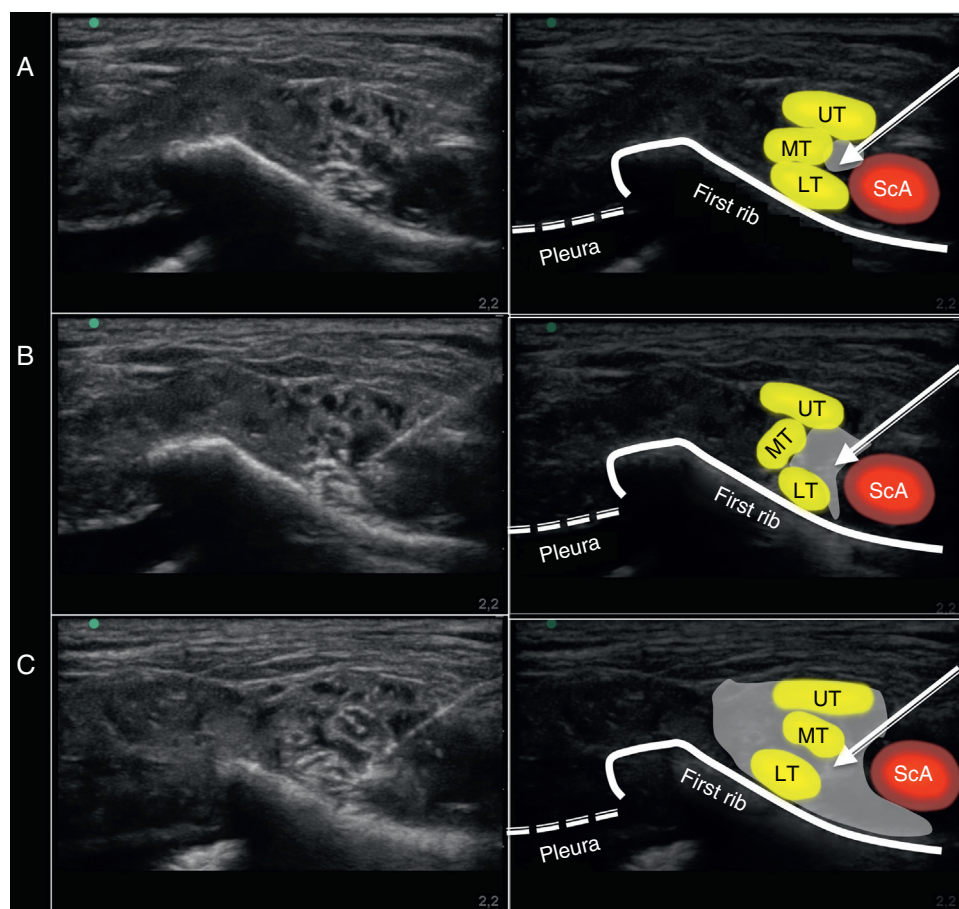

Fig. 1 – Ultrasound image captured during the administration of the supraclavicular block using a medial approach on the anatomic specimen. (A) Position of the needle at the injection site. (B) Ultrasound image during the 10 ml injection. (C) Ultrasound image after completing the 20 ml injection. ScA, subclavian artery; UT, upper trunk; MT, middle trunk; LT, lower trunk. The arrow points toward the position of the neurostimulation needle. The gray shade shows the distribution of the volume injected at the injection site evaluated with ultrasound. Source: authors.

elbow surgery, and 5 hand surgeries). Seven of the 10 patients were females and three males, with mean age of 56 ± 15 years, 68 ± 10 kg of body weight, 163 ± 11 cm, with a BMI of 26 ± 3 .

The technique was performed without any associated secondary complications (vessel puncture, pneumothorax, hemi-diaphragmatic paralysis) in the 10 patients, with a 9 ± 4 -min duration. The affected extremity was the right side in 4 patients and the left in 6 patients. During the needle manipulation one of the patients reported paresthesia that was immediately resolved after removal of the needle. The motor response to neurostimulation exhibited an intensity of >0.3 mA in 8 patients (80%). None of the patients developed post-block neurological deficit.

The block was effective in all patients. 7 of them (70%) experienced a surgical sensory block after 5 min, 8 patients after 15 min, in 9 patients after 25 min and the 10 of them after 35 min, in the area between C6 and C8. Complete motor block was achieved in 6 patients after 5 min, in 8 patients at 15 min, in 9 patients at 25 min, and in the 10 of them at 35 min (Fig. 4).

The palmar T° of the blocked extremity increased significantly 5 min post-block ($32.5 \pm 1.8^\circ\text{C}$ to $33.4 \pm 1.7^\circ\text{C}$; $p=0.047$),

without any T° changes in the contralateral palm ($32.1 \pm 2.4^\circ\text{C}$ to $32.1 \pm 2.2^\circ\text{C}$; $p=1$) (Fig. 5).

The diameter of the humeral artery did not show any significant changes after the block (36 ± 5 mm to 39 ± 4 mm; $p=0.064$), while the HAF increased significantly 5 min after the block (105 ± 70 ml/min to 192 ± 97 ml/min; $p=0.007$). The PI in the thumb of the blocked extremity increased significantly from 5 ± 3 to 10 ± 3 ($p=0.002$) 5 min after the block and from 5 ± 3 to 10 ± 3 ($p=0.002$) 15 min after the block. A remarkable decrease in the PI of the contralateral extremity was observed, 5 min after the end of the block, from 6 ± 4 to 4 ± 3 ; $p=0.041$ and at 15 min a drop from 6 ± 4 to 4 ± 3 ; $p=0.009$ (Fig. 6).

Discussion

The supraclavicular BPB has the advantage of a bundled anatomy of the superior trunk (with its anterior, posterior, and suprascapular divisions), the middle trunk and the lower trunk.¹⁴ The proposed technique combines the two basic concepts of regional anesthesia: the nervous sheath, and the

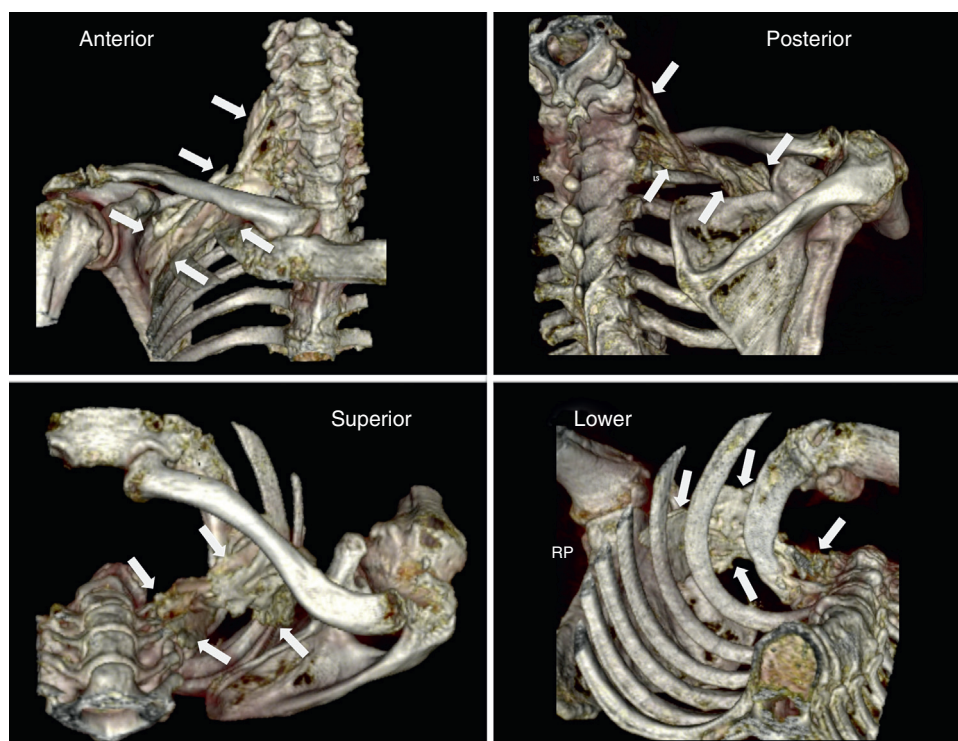

Fig. 2 – 3-D reconstruction (scanner) of the distribution of the contrast medium following a medial supraclavicular block on the anatomical specimen. The white arrows indicate the limits of the diffusion. Please note the craniocaudal distribution from the supraclavicular area to the infraclavicular region of the brachial plexus, in proximity to the choracoid process. Source: authors.

perivascular approaches (to access the sheath of the neurovascular bundle), developed by Winnie in the 60s–70s.^{1,7,20} Hence, the ultrasound-guided approach herein described focuses on the subclavian vein and suggests that this vein should be an integral part of the neurovascular complex. The close relationship of the three nerve components of the BP (upper, middle, and lower trunks within their nerve sheath), together with the fourth structure – the subclavian vein – localized medially to these trunks, comprise the neuromuscular bundle. The target is precisely the center of this neuromuscular bundle (lateral to the artery, medial to the middle trunk, deep in the upper trunk, and superficial in the inferior trunk). The association between a central position and the fascia enables a broad distribution around and throughout the nerve structure of the plexus with a single point injection.

While the medial to lateral direction of the needle in the approach suggested puts the needle away from the pleura, the technique herein discussed could be considered in the future as a means to reduce the incidence of the most feared complication of supraclavicular block: i.e., pneumothorax. However, given the low incidence of this complication, it may be difficult to show proof beyond a common sense argument. Another potential advantage is the lateral distribution of the anesthetic rather than a medial spread. However, we cannot proof that this approach may impact the incidence of hemidiaphragmatic paralysis, paralysis of the recurrent laryngeal nerve and vascular puncture, as compared to the classical

lateral to medial approach, though other authors have suggested likewise.^{7-9,14,15}

The history of this ultrasound-guided approach dates back to the anteroposterior or plumb-line approaches suggested by Brown⁷ to avoid pneumothorax as a complication, until the description by Pham-Dang that evaluated the advantages of this lateral direction of the needle for inserting catheters and a more distal and homogenous distribution of the LA to achieve a metameric block on the more proximal areas of the extremity (C5, C6 and C7) and of the more distal areas of C8 and T1 that require longer times to be affected.¹² The rate of onset of the sensory block during the exploration of C6 and C7 was longer as compared to C8 which was just 5 min post-block (see Fig. 5), similar to the onset of the motor block. This is consistent with the pattern of sensory and motor block onset described in other trials, where the most distal metameric area takes longer to block.¹¹

The associated sympathetic block causes vasodilatation and increased blood flow. This effect was overtly manifested in our trial with early changes occurring when measuring the PI, the T° and the HAF rate in the blocked extremity. These reflect a decrease of the vasomotor tone.^{17,21-23} Most of the hemodynamic changes occurred 5 min after the block, probably because the diameter of the sympathetic nervous fiber is smaller as compared against the diameter of a motor or a sensitive fiber.^{22,23} The increased HAF rate is due to changes in the peripheral vascular resistances.^{16,17} However, it is impossible

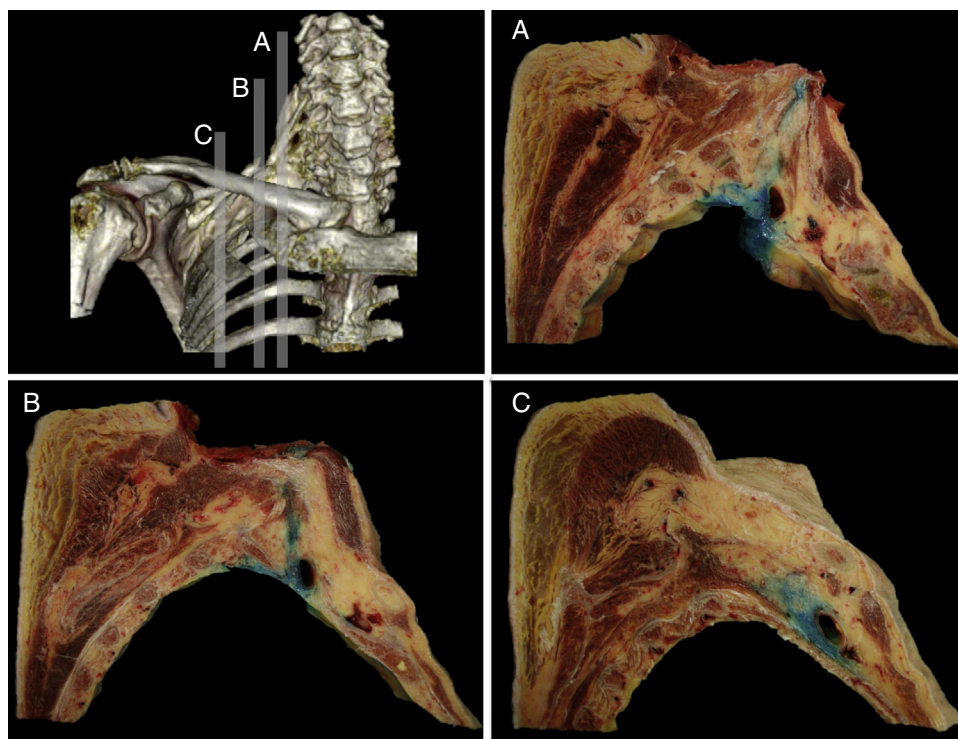

Fig. 3 – Sagittal anatomical sections from the anatomical specimen showing the methylene blue diffusion from the supraclavicular interscalene region (A), at the puncture point (B), and the medial infraclavicular aspect of the choracoid process (C). In every case, the methylene blue distributed around the neurovascular components of the brachial plexus. Source: authors.

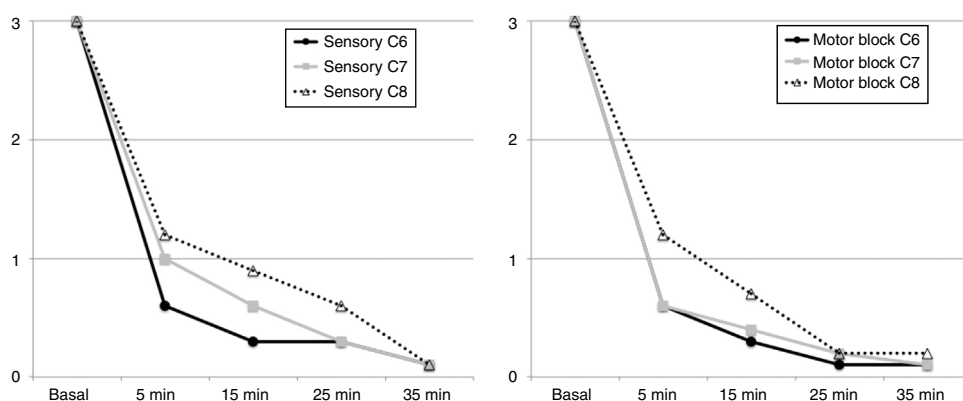

Fig. 4 – Evolution of the sensory and motor blocks following SCB. The values observed correspond to the mean of the cases. Source: authors.

to ascertain that these changes associated with the sympathetic block are predictors of the block efficacy, including among other reasons that there were no failed blocks in our study. Neither is it possible to assess whether any of the parameters measured (IP, T° or flow) has more or less predictive value with regards to the onset of the block, since the assessment after 5 min showed significant changes in the three parameters and the sample size was small. Despite these limitations, we believe that the simplicity of the measure, and its non-invasive nature, makes PI a potential monitoring tool for the future.

Just doing an ultrasound-guided SCB involves less complications because of the ability to visualize structures that are prone to injury and to evaluate the distribution of the local anesthetic.²⁴ A report on 510 patients by Perlas et al.⁹ did not show any cases of pneumothorax when performing a SCB with a medial to lateral needle approach, or with a lateral to medial approach. There were no pneumothorax events in our trial and this is consistent with the literature. The only adverse effect a patient presented was Horner's syndrome. We are not aware of any cases of asymptomatic ipsilateral hemidiaphragmatic paralysis since no specific studies were

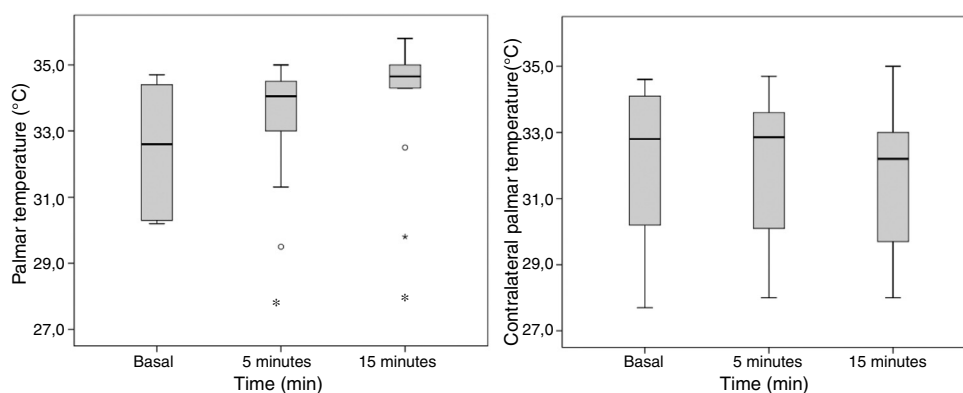

Fig. 5 – Boxplott showing the changes in palmar T° over the blocked and the contralateral sides at baseline, after 5 and 15 min post SCB-Med. * $p < 0.05$ versus the baseline.
Source: authors.

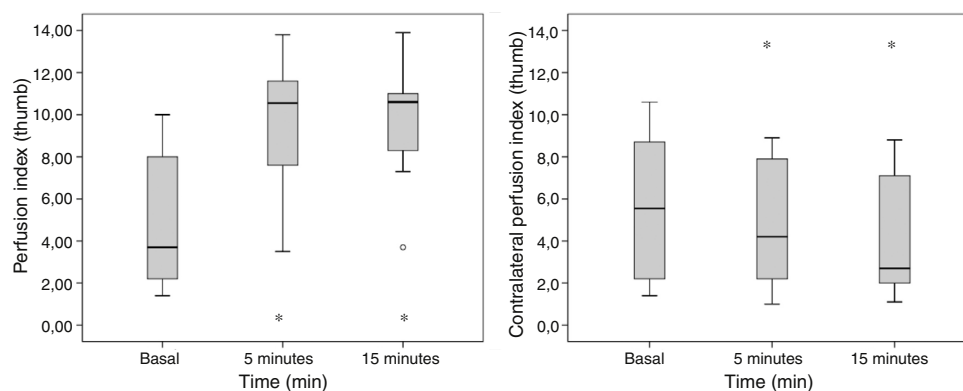

Fig. 6 – Boxplott illustrating the changes in PI of the blocked and the contralateral side at baseline, at 5 and 15 min after the end of the SCB-Med. * $p < 0.05$ versus the baseline.
Source: authors.

done on the diaphragmatic function in any of the patients.²⁴ The paresthesia reported by 1 patient (10%) – described as painful but transient – was observed during the insertion of the neurostimulation needle; however, no post-bloc neurological deficit was ever reported. The objective and the characteristics of the observational study herein discussed hinder any considerations with regards to improved safety versus other SC approaches, though the Brown and Pham-Dang techniques similar to our proposal, were introduced on the basis or improved safety.

Conclusion

The ultrasound-guided MSCB as presented, with a 20 ml volume, achieves adequate diffusion of the LA into the periclavicular space, from the roots of the BP (innerscalene) to the secondary trunks (infraclavicular), resulting in a highly significant efficacy of the block. A second characteristic is that the rises in IP, the distal T° , and the HAF rate are seen early after the block. Since PI is an objective, easy to quantify measurement that causes no discomfort and does not need patient cooperation, IP could be a potential future monitoring tool for

post-block clinical evaluation. Any future large clinical trials shall take into consideration the role of this ultrasound-guided SC approach versus other BP approaches, and establish the potential advantages in terms of safety.

Ethical disclosures

Protection of human and animal subjects. The authors declare that no experiments were performed on humans or animals for this study.

Confidentiality of data. The authors declare that they have followed the protocols of their work center on the publication of patient data.

Right to privacy and informed consent. The authors declare that no patient data appear in this article.

Funding

None.

Conflicts of interest

The authors have no conflicts of interest to declare.

REFERENCES

1. Winnie AP, Franco CD. Supraclavicular approaches to brachial plexus anesthesia. *Tech Reg Anesth Pain Manag.* 1997;1:144-50.
2. Franco CD. The subclavian perivascular block. *Tech Reg Anesth Pain Manag.* 1999;3:212-6.
3. Miller RD. Anesthesia regional. In: Miller RD, editor. *Anesthesia*. Octava Ed. Barcelona, España: Elsevier; 2015. p. 1405-40.
4. Hadzic A. Hadzic's peripheral nerve blocks and anatomy for ultrasound-guided regional anesthesia. 2nd ed. New York: McGraw-Hill; 2012. p. 4216-33.
5. Kulempkaff D. Die Anesthesierung des plexus brachialis. *Zentralbl Chir.* 1911;38:1337.
6. Winnie AP, Collins VJ. The subclavian perivascular technique of brachial plexus anesthesia. *Anesthesiology.* 1964;25:353-63.
7. Brown DL, Cahill DR, Bridenbaugh LD. Supraclavicular nerve block: anatomic analysis of a method to prevent pneumothorax. *Anesth Analg.* 1993;76:530-4.
8. Pham-Dang C, Gunst JP, Gouin F, Poirier P, Touchais S, Meunier JF, et al. A novel supraclavicular approach to brachial plexus block. *Anesth Analg.* 1997;85:111-6.
9. Perlas A, Lobo G, Lo N, Brull R, Chan VW, Karkhanis R. Ultrasound-guided supraclavicular block: outcome of 510 consecutive cases. *Reg Anesth Pain Med.* 2009;34:171-6.
10. De Andrés J, Sala-Blanch X. Ultrasound in the practice of brachial plexus anesthesia. *Reg Anesth Pain Med.* 2002;27:77-89.
11. Subramanyam R, Vaishnav V, Chan VW, Brown-Shreves D, Brull R. Lateral versus medial needle approach for ultrasound-guided supraclavicular block: a randomized controlled trial. *Reg Anesth Pain Med.* 2011;36:387-92.
12. Marhofer P, Harrop-Griffiths W, Willschke H, Kirchmair L. Fifteen years of ultrasound guidance in regional anaesthesia: Part 2. Recent developments in block techniques. *Br J Anaesth.* 2010;104:673-83.
13. Soares LG, Brull R, Lai J, Chan VW. Eight ball, corner pocket: the optimal needle position for ultrasound-guided supraclavicular block. *Reg Anesth Pain Med.* 2007;32:94-5.
14. Chan VW, Perlas A, Rawson R, Odukoya O. Ultrasound-guided supraclavicular brachial plexus block. *Anesth Analg.* 2003;97:1514-7.
15. Feigl G1, Fuchs A, Gries M, Hogan QH, Weninger B, Rosmarin W. A supraomohyoid plexus block designed to avoid complications. *Surg Radiol Anat.* 2006;28:403-8.
16. Galvin EM, Niehof S, Verbrugge SJ, Maissan I, Jahn A, Klein J, et al. Peripheral flow index is a reliable and early indicator of regional block success. *Anesth Analg.* 2006;103:239-43.
17. Iskandar H, Wakim N, Benard A, Manaud B, Ruel-Raymond J, Cochard G, et al. The effects of interscalene brachial plexus block on humeral arterial blood flow: a Doppler ultrasound study. *Anesth Analg.* 2005;101:279-81.
18. Minville V, Gendre A, Hirsch J, Silva S, Bourdet B, Barbero C, et al. The efficacy of skin temperature for block assessment after infraclavicular brachial plexus block. *Anesth Analg.* 2009;108:1034-6.
19. Hermanns H, Braun S, Werdehausen R, Werner A, Lipfert P, Stevens MF. Skin temperature after interscalene brachial plexus blockade. *Reg Anesth Pain Med.* 2007;32:481-7.
20. Winnie AP, Radonjic R, Akkineni SR, Durrani Z. Factors influencing distribution of local anesthetic injected into the brachial plexus sheath. *Anesth Analg.* 1979;58:225-34.
21. Tutoglu A, Boyaci A, Küçü A, Şakalar A, Sert H, Yalçın Ş. Perfusion index is increased in acute complex regional pain syndrome type 1. *Arch Rheumatol.* 2015;30:40-4.
22. Li J, Karmakar MK, Li X, Kwok WH, Ngan Kee WD. Regional hemodynamic changes after an axillary brachial plexus block: a pulsed-wave Doppler ultrasound study. *Reg Anesth Pain Med.* 2012;37:111-8.
23. Kus A, Gurkan Y, Gormus SK, Solak M, Tokur K. Usefulness of perfusion index to detect the effect of brachial plexus block. *J Clin Monit Comput.* 2013;27:325-8.
24. Yang CW, Kwon HU, Cho CK, Jung SM, Kang PS, Park ES, et al. A comparison of infraclavicular and supraclavicular approaches to the brachial plexus using neurostimulation. *Korean J Anesthesiol.* 2010;58:260-6.